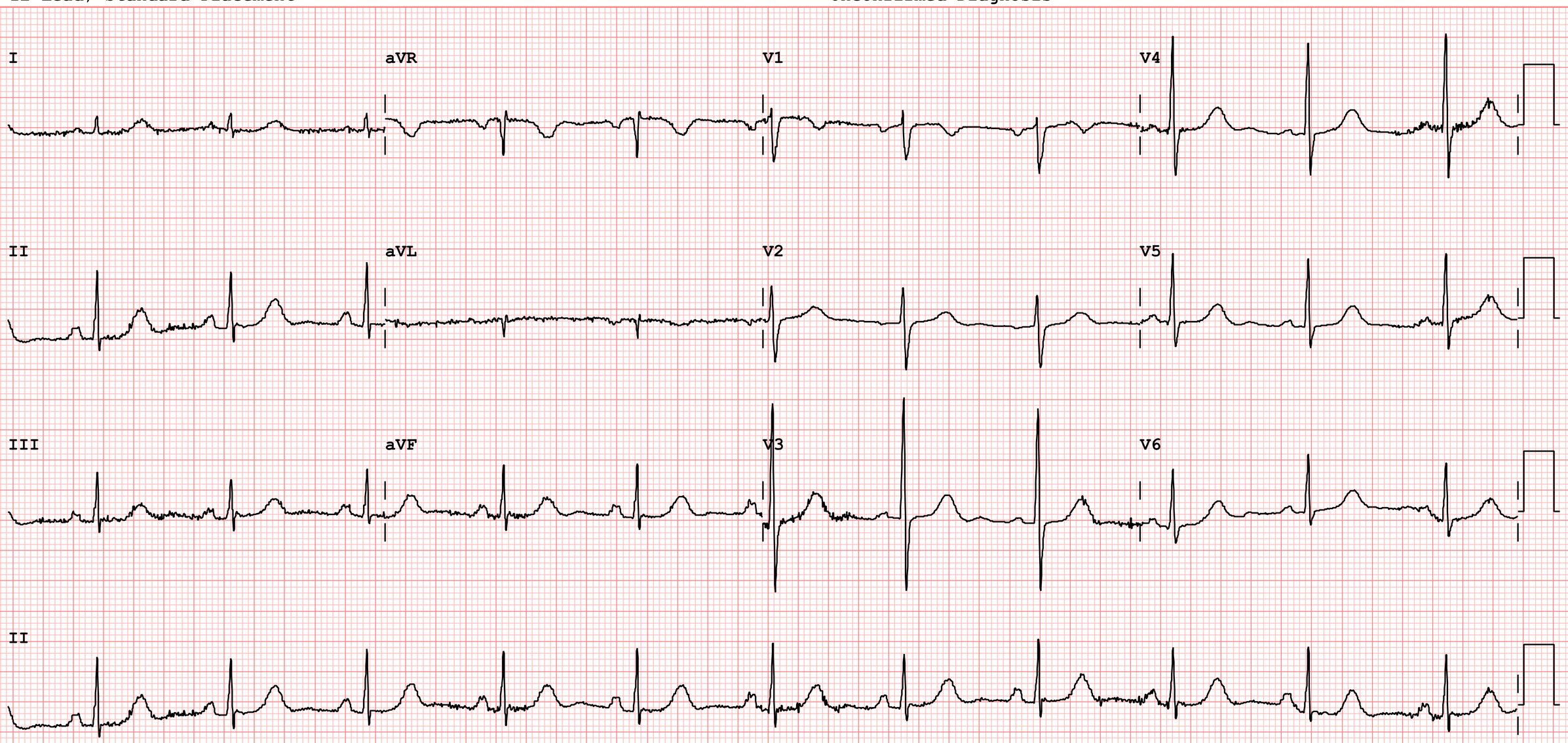
PONNAM SARAMMA 02/10/2020 10:33:53

70 Years Female SRINIVASA HEART CENTRE,HNK,WGL.

Rate	67	. SINUS RHYTHM	normal P axis, V-rate 50- 99
RR	896	. PROBABLE LEFT ATRIAL ENLARGEMENT	P >50mS, <-0.10mV V1
PR	168	. NONSPECIFIC INTRAVENTRICULAR CONDUCTION DELAY	QRSd >115mS, not LBBB/RBBB
QRSD	116		
QT	434		
QTcB	458		
QTcF	450		
--AXIS--			
P	73		
QRS	76		
T	68		

- ABNORMAL ECG -

12 Lead; Standard Placement Unconfirmed Diagnosis



Device: Speed: 25 mm/sec Limb: 10 mm/mV Chest: 10.0 mm/mV F 60~ 0.15-150 Hz 100B CL P?